Warm-Up: The Vertebral Column - A p155-165

Short Answer

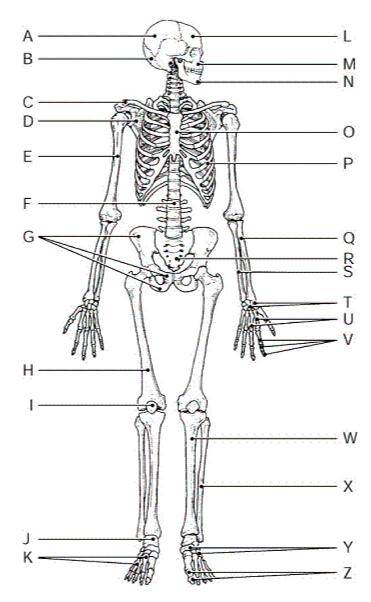

Figure 5.2

Using Figure 5.2, identify the following:

- 1. The frontal bone is indicated by letter _____.
- 2. The femur is indicated by letter _____.
- 3. The tibia is indicated by letter ______.

	4.	The sternum is indicated by letter			
	5.	The radius bone is indicated by letter		<u></u> .	
	6.	The mandible is indicated by letter		÷	
	7.	The carpals indicated by letter			
	8.	The greater tubercle and trochlea are bone markings situated on the bone marked by letter			
	9.	The ilium, pubis, and ischium fuse to form the bone marked by letter			
Multi	ple C	Choice: Identify the choice that best completes the	sta	tement or answers the question.	
	10.		D	nd: tarsals metacarpals	
	11.		_	twelve fifteen	
	12.	(a) floating ribs, true ribs, false ribs	D	r to inferior: true ribs, floating ribs, false ribs false ribs, floating ribs, true ribs	
	13.	The sternum is the result of fusion of three b ischium, ilium, coccyx pubis, ischium, ilium manubrium, body, xiphoid process jugular notch, sternal angle, xiphisternal true ribs, manubrium, xiphoid process			

Name: _____

ID: A